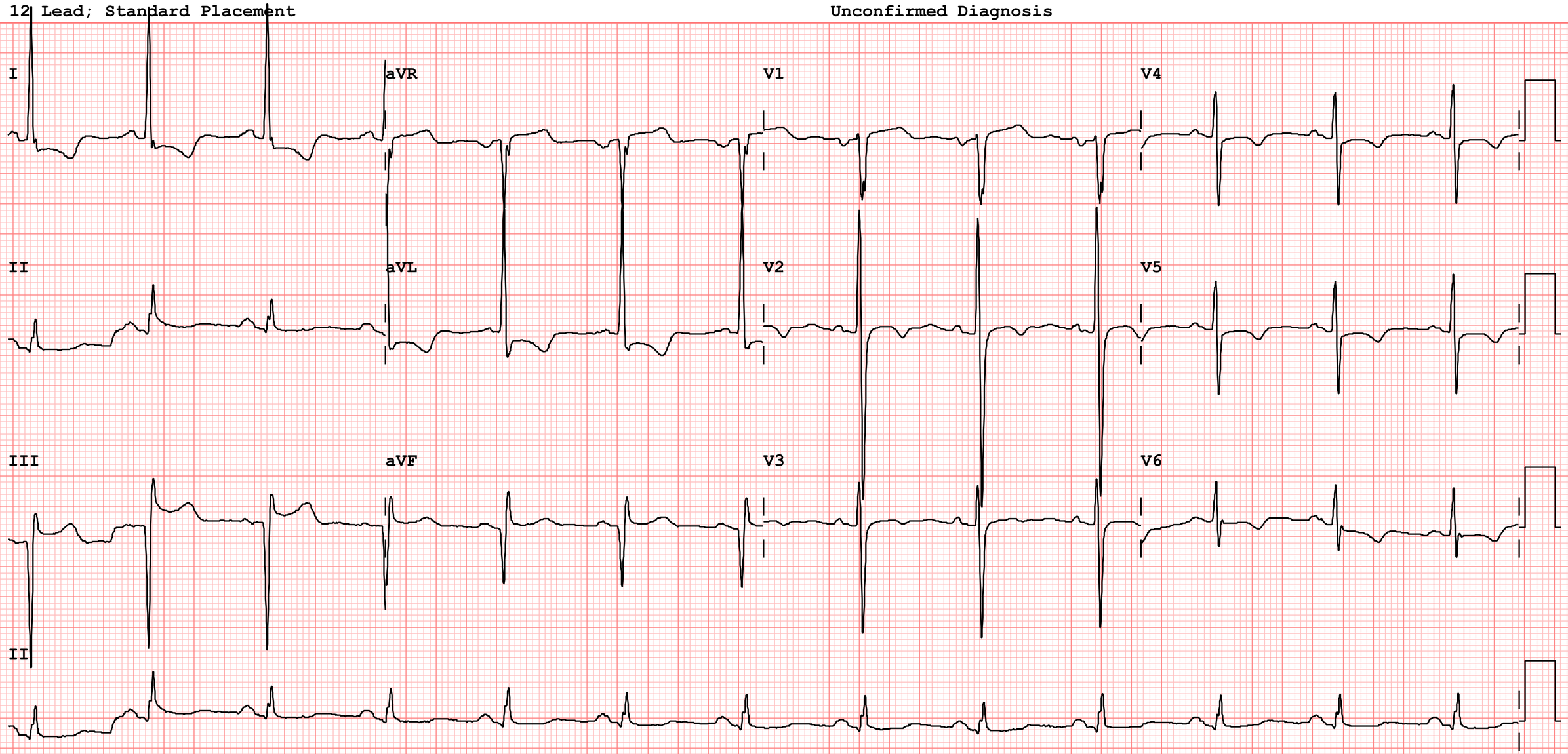
**PESALA KOMRELLY** 01/05/2024 10:57:25

70 Years Male SRINIVASA HEART CENTRE,HNK,WGL.

| | | |
|---|---|---|
| Rate | 77 | . SINUS RHYTHM.....normal P axis, V-rate 50- 99 |
| RR | 779 | . ABNORMAL R-WAVE PROGRESSION, LATE TRANSITION.....QRS area<0 in V5/V6 |
| PR | 162 | . LVH WITH SECONDARY REPOLARIZATION ABNORMALITY.....multi-LVH criteria, abnrm ST-T |
| QRSD | 90 | . PROBABLE INFERIOR INFARCT, RECENT.....Q>25mS, ST>0.07mV, T neg, II-aVF |
| QT | 384 | |
| QTcB | 435 | |
| QTcF | 417 | |
| --AXIS-- | | |
| P | 37 | |
| QRS | -12 | |
| T | 155 | |

- ABNORMAL ECG -

12 Lead; Standard Placement Unconfirmed Diagnosis




Device: Speed: 25 mm/sec Limb: 10 mm/mV Chest: 10.0 mm/mV F 60~ 0.15-150 Hz 100B CL P?